

III SIMPÓSIO DE MANEJO MULTIDISCIPLINAR DE TUMORES HEPATOBILIOPANCREÁTICOS



MÓDULO METÁSTASES HEPÁTICAS DE TUMORES COLORRETAIS

► **14 de dezembro**
8h às 14h

► **Auditório Kleinberger**
Avenida Albert Einstein, 701 | Morumbi | São Paulo/SP

CASO CLÍNICO

Orlando Jorge M. Torres

Professor Titular e Chefe do Serviço de
Cirurgia do Aparelho Digestivo
Unidade Hepatopancreatobiliar
Universidade Federal Maranhão - Brasil

CASO CLÍNICO

- ❑ AHSB, Fem, 52a
- ❑ Neoplasia de retossigmoide
- ❑ Lesões no fígado
- ❑ Resossigmoidectomia + colostomia
- ❑ Quimioterapia: Xelox + Folfiri

TOMOGRAFIA

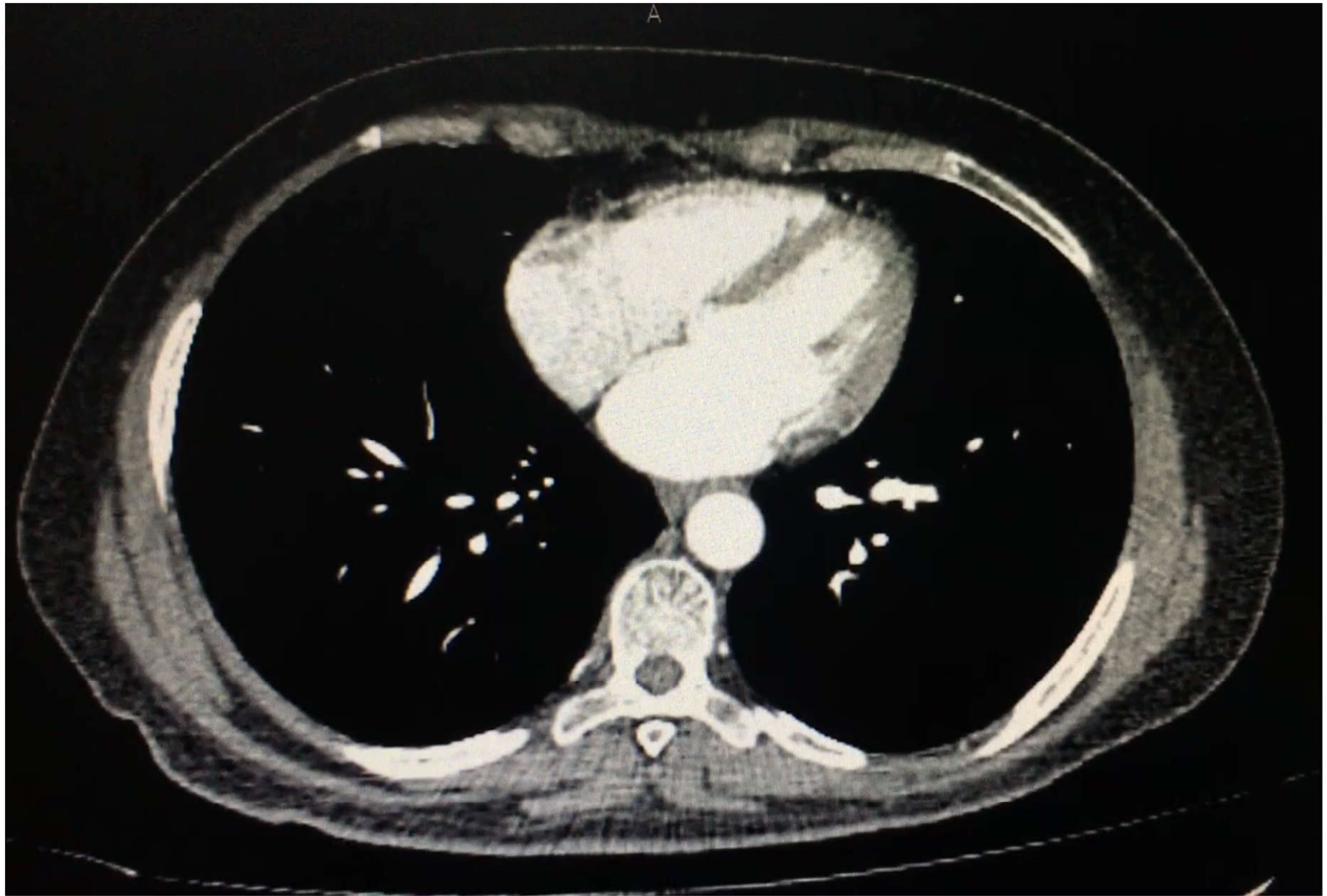

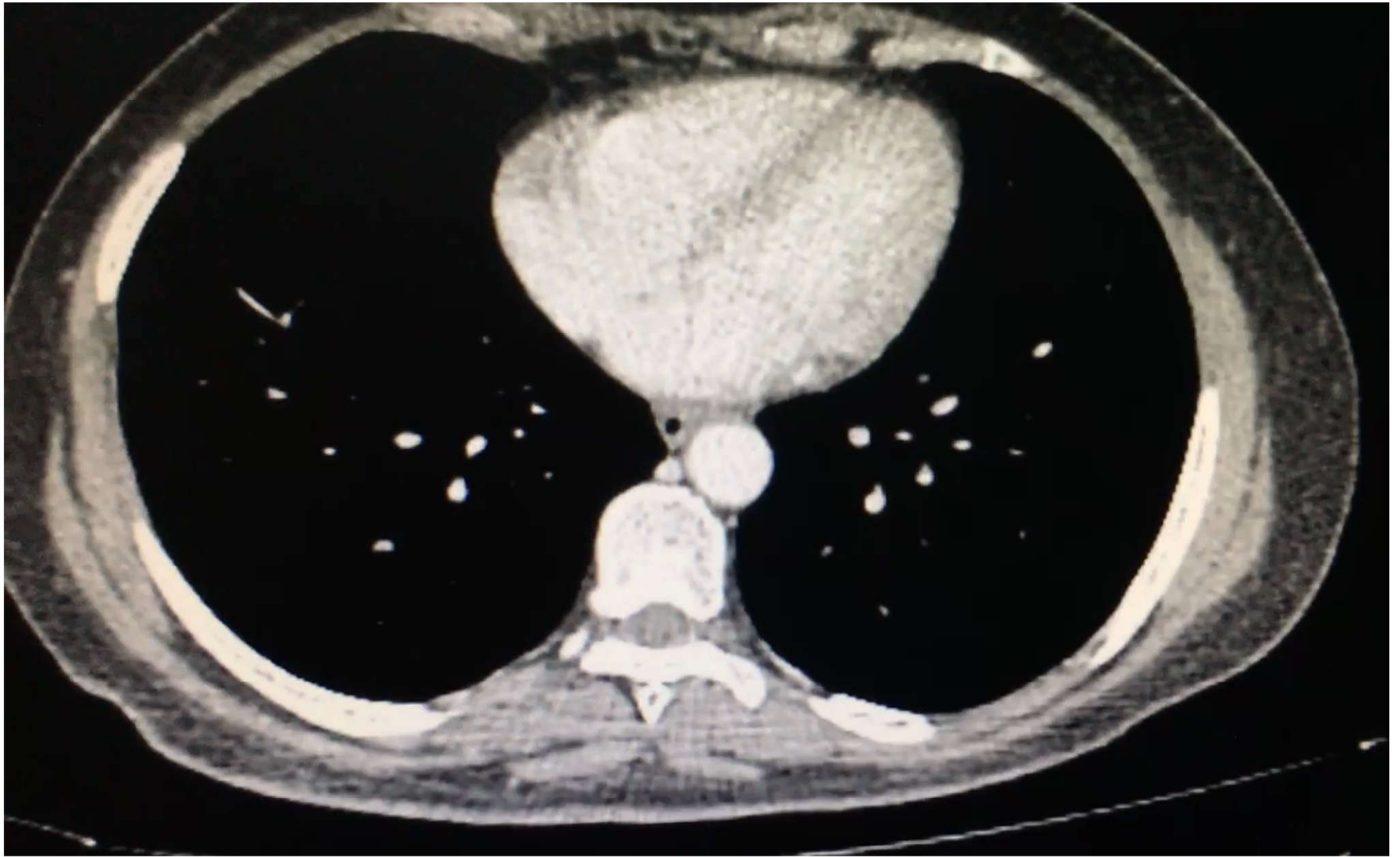

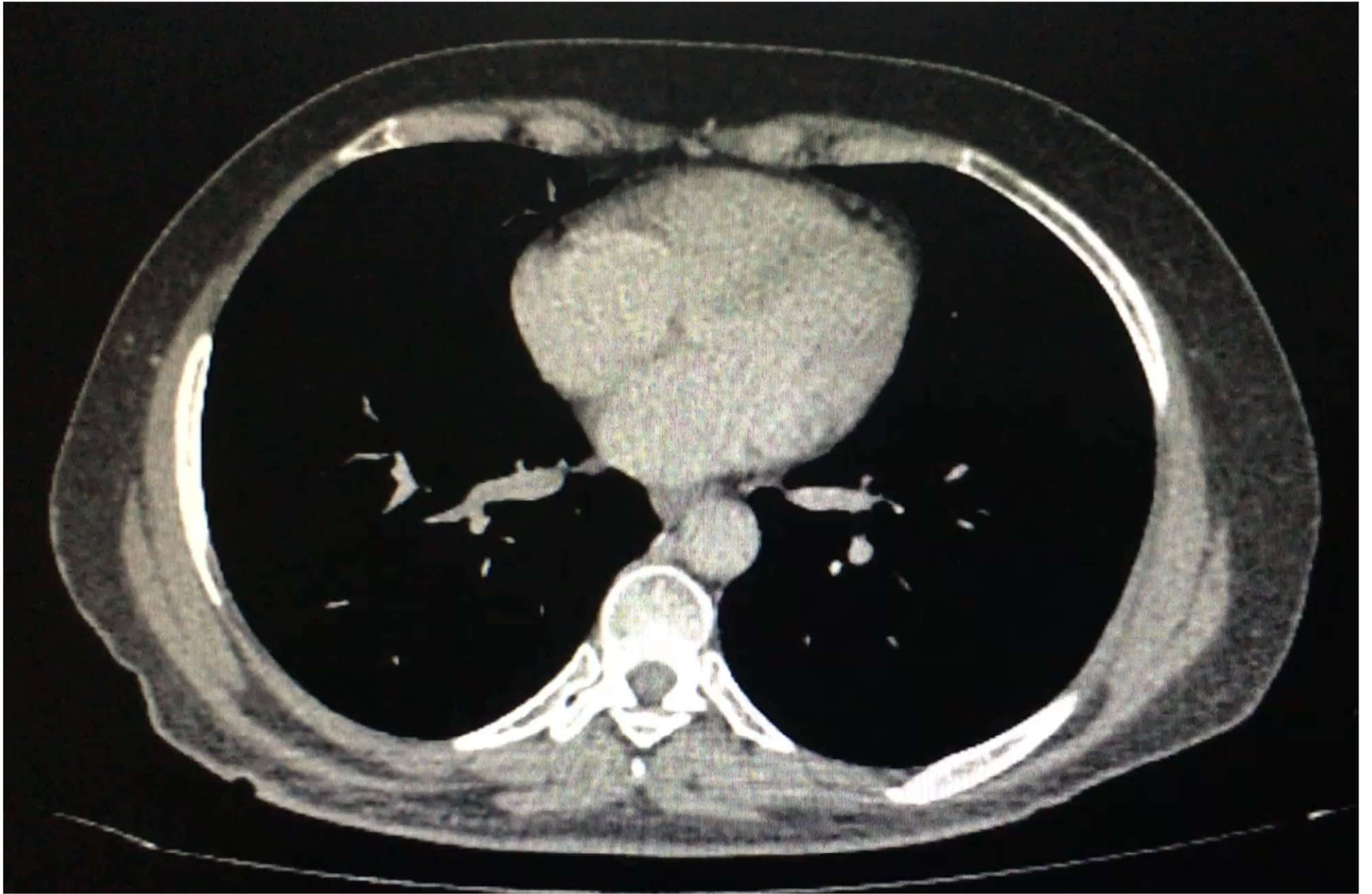

RNM

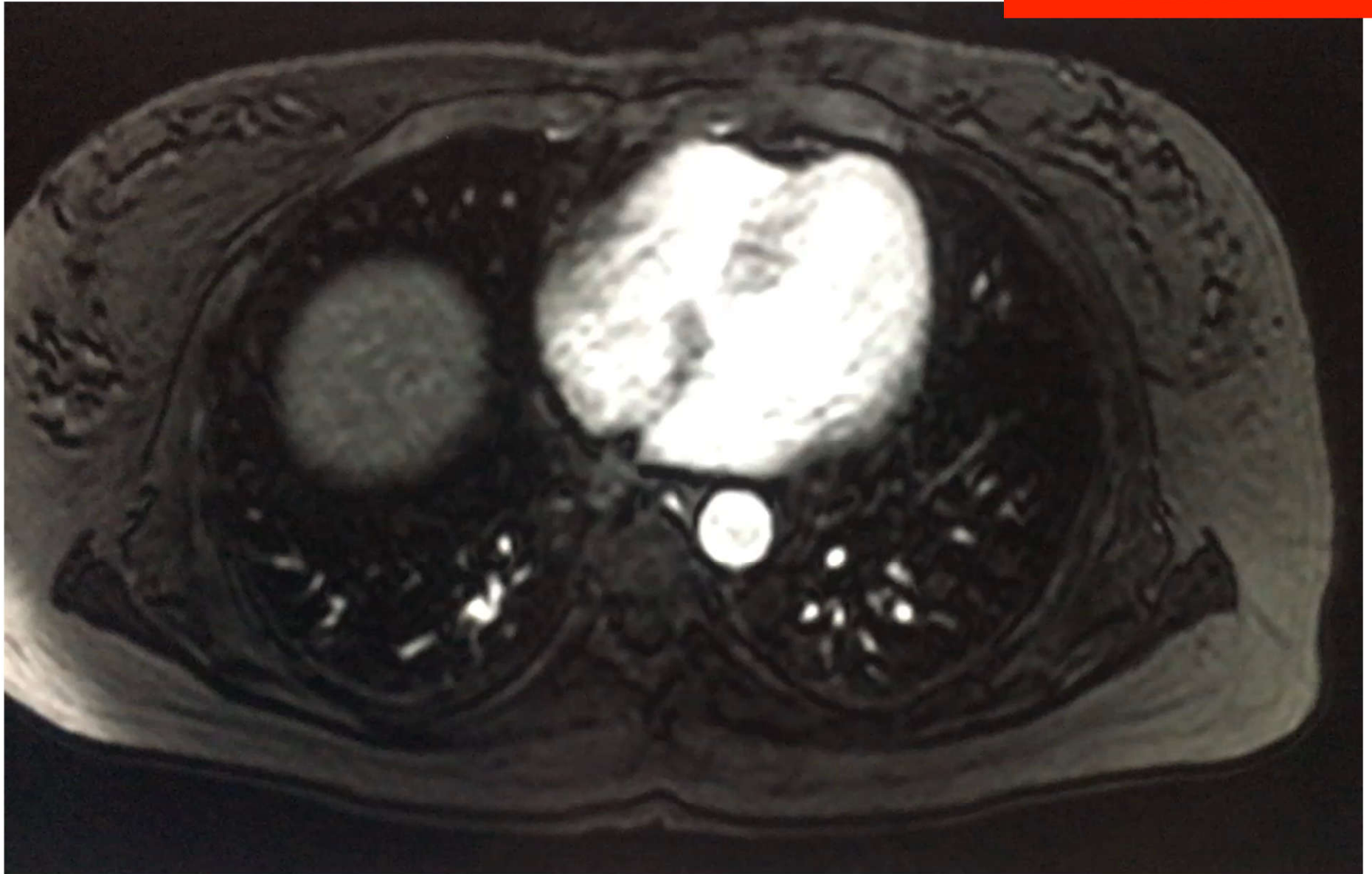

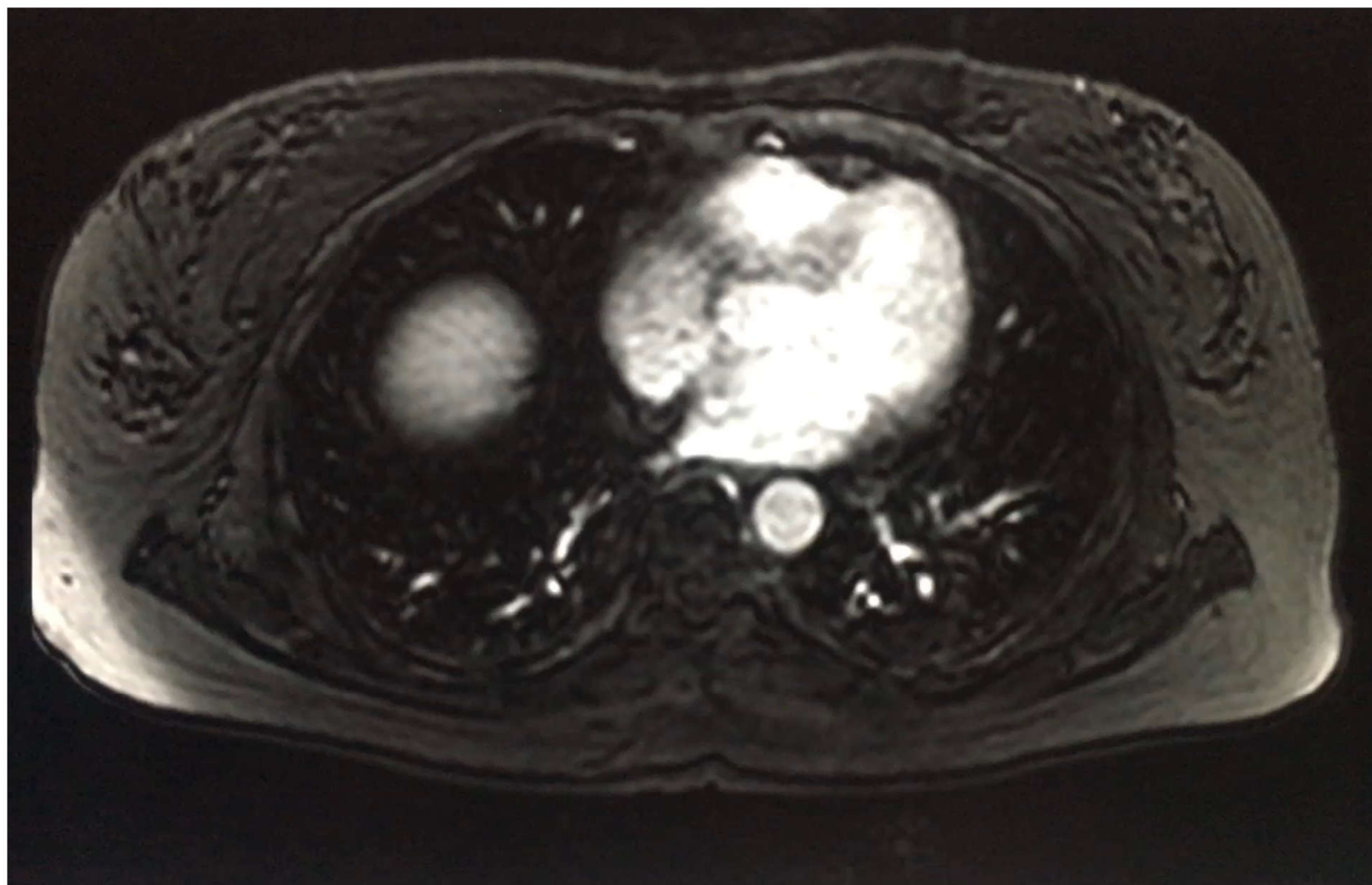

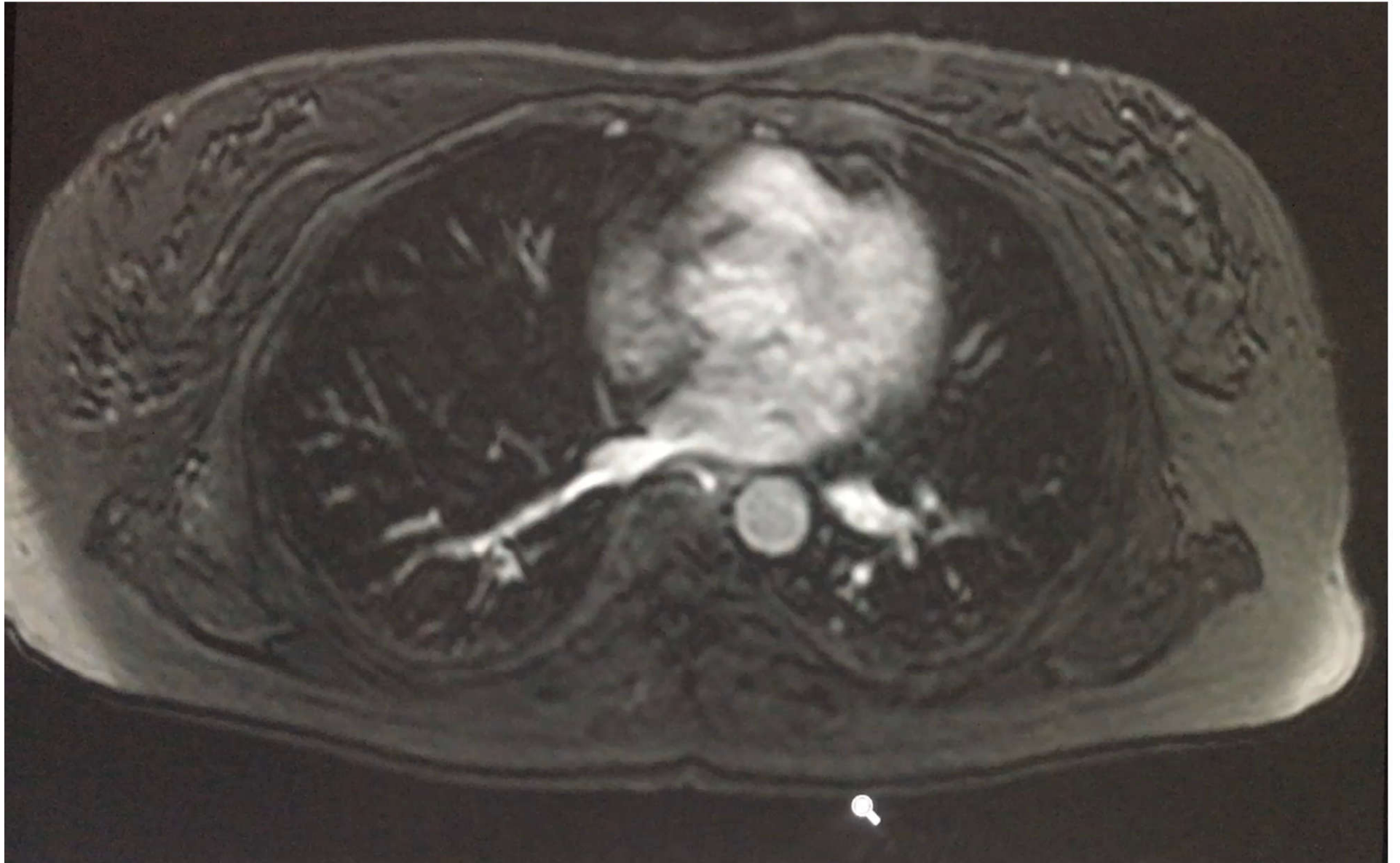

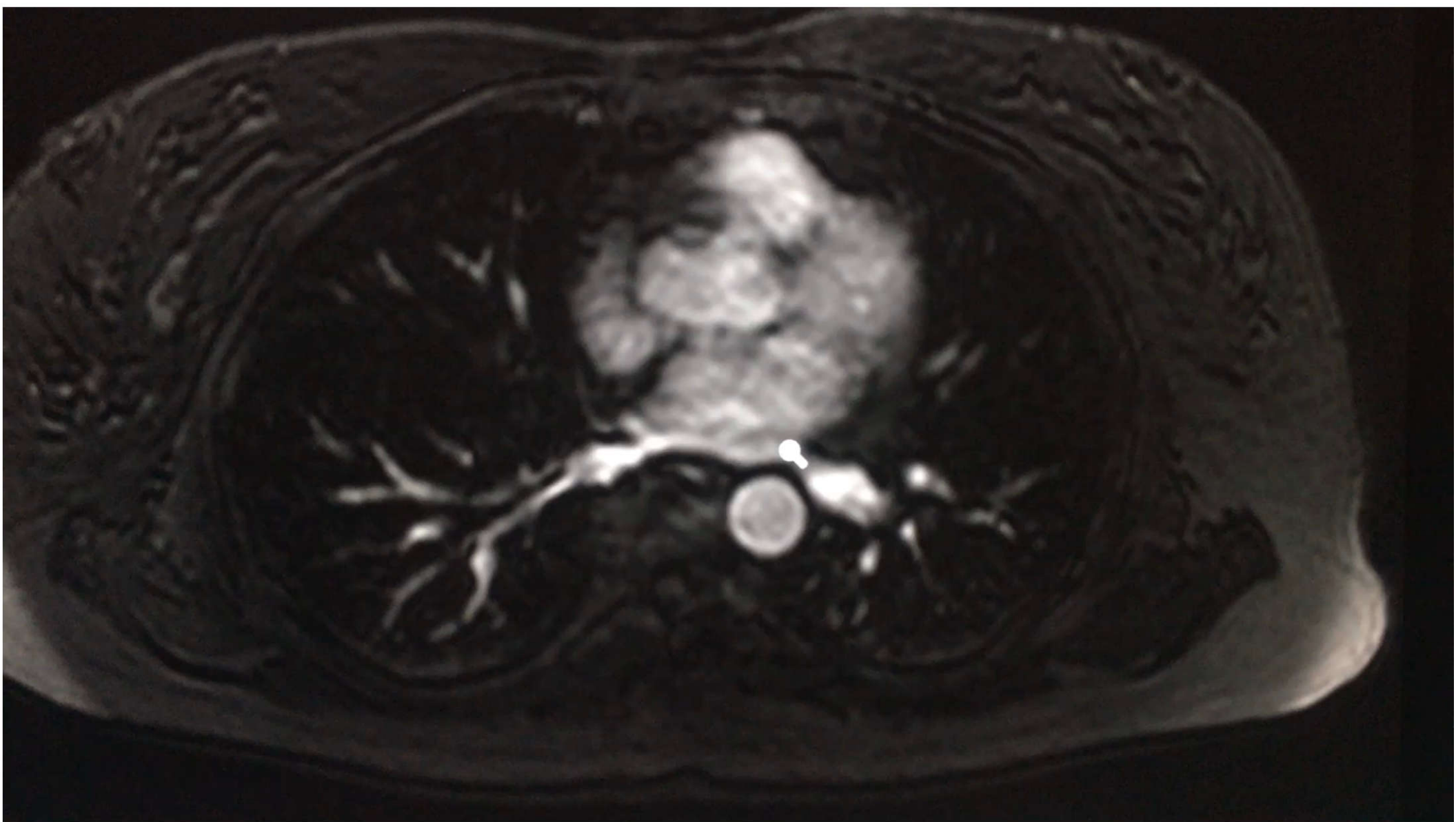

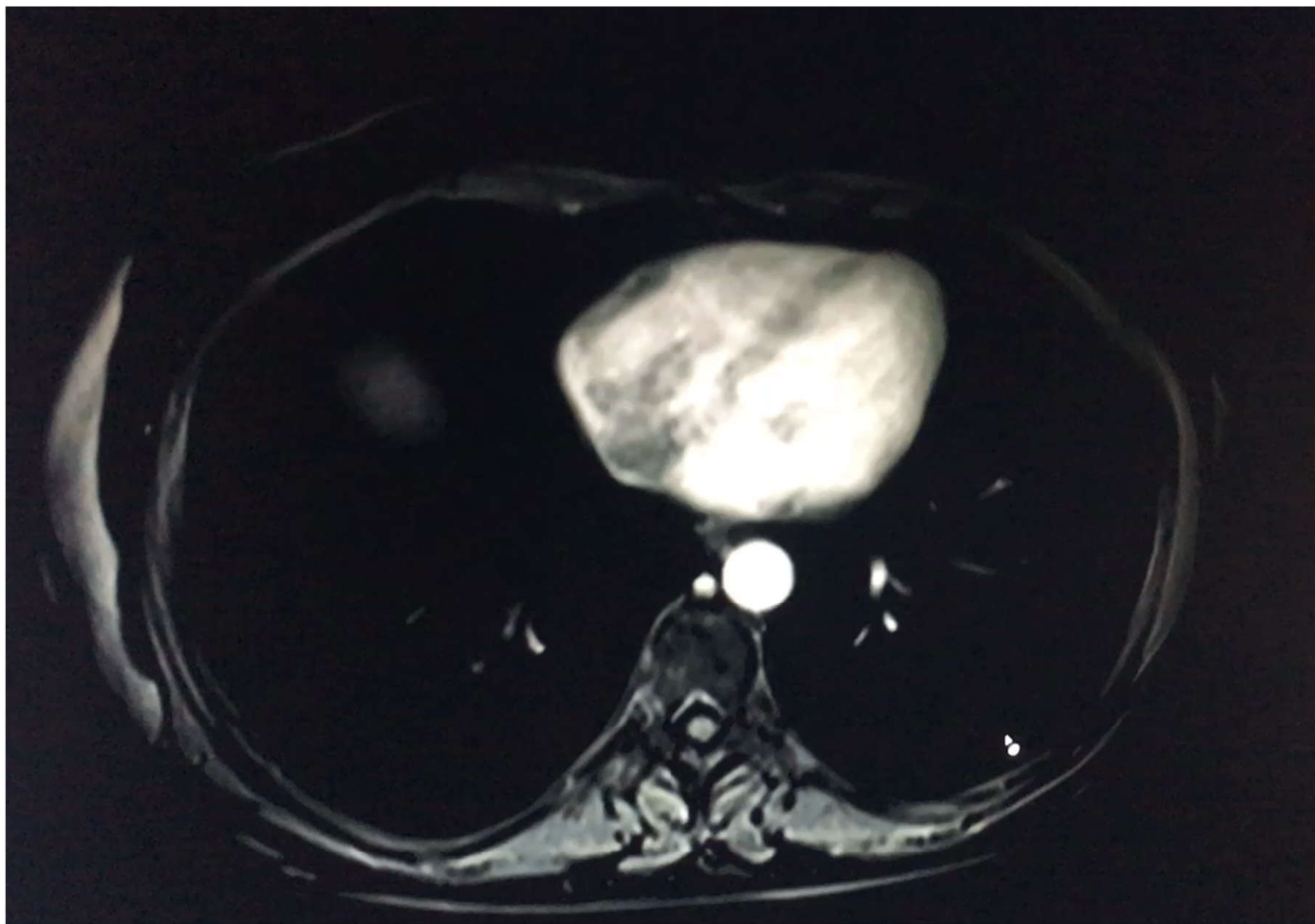

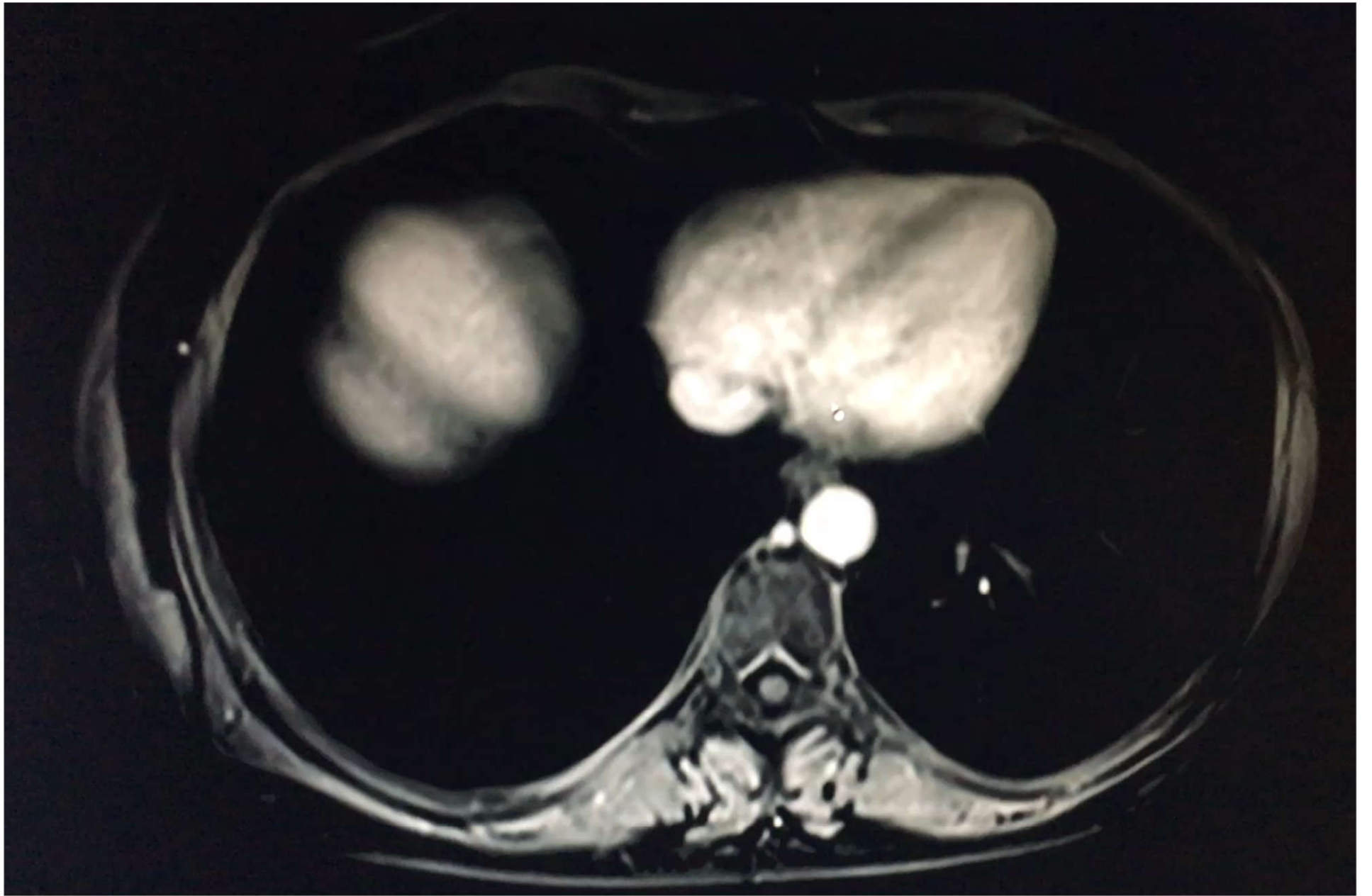

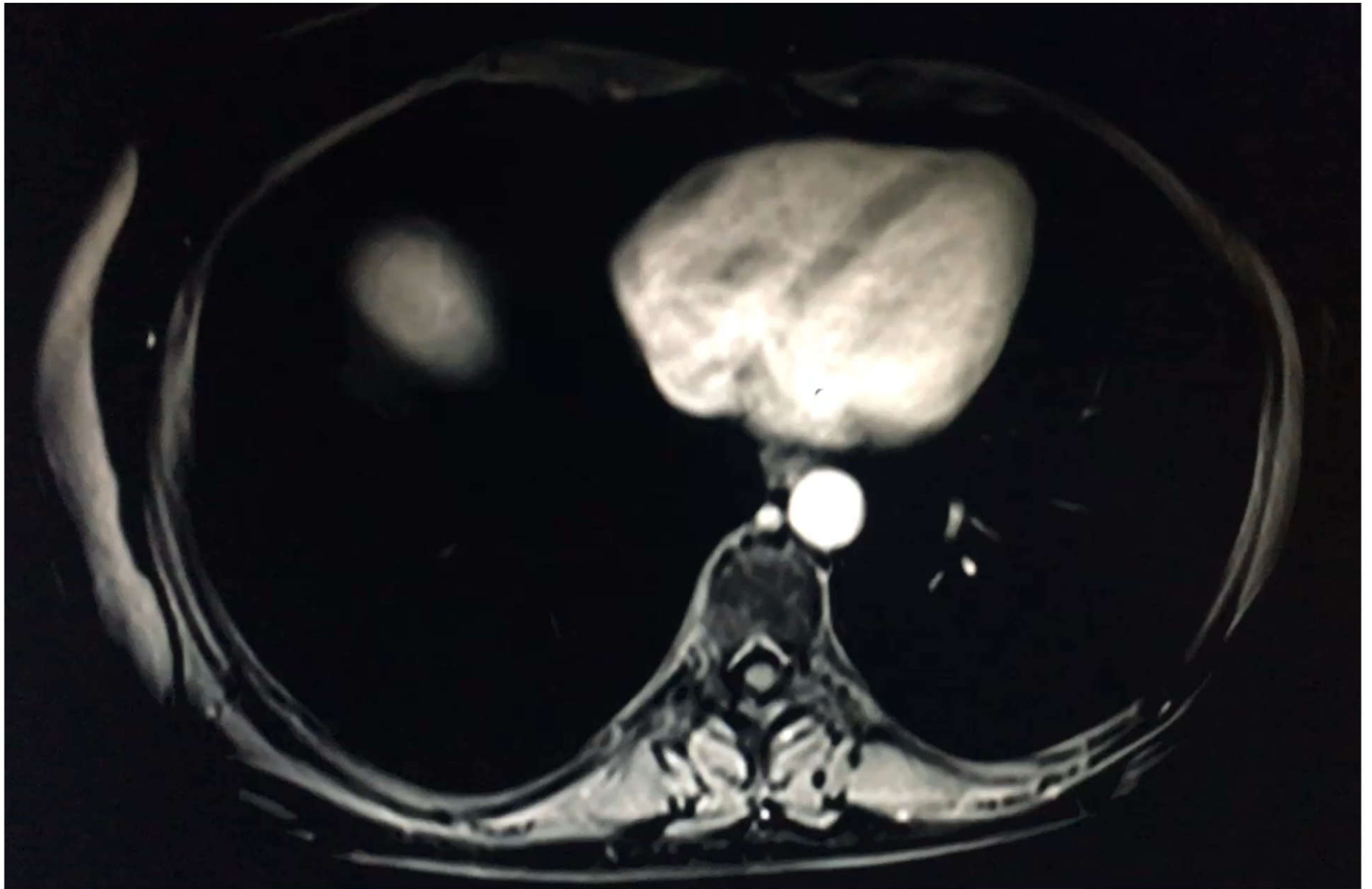

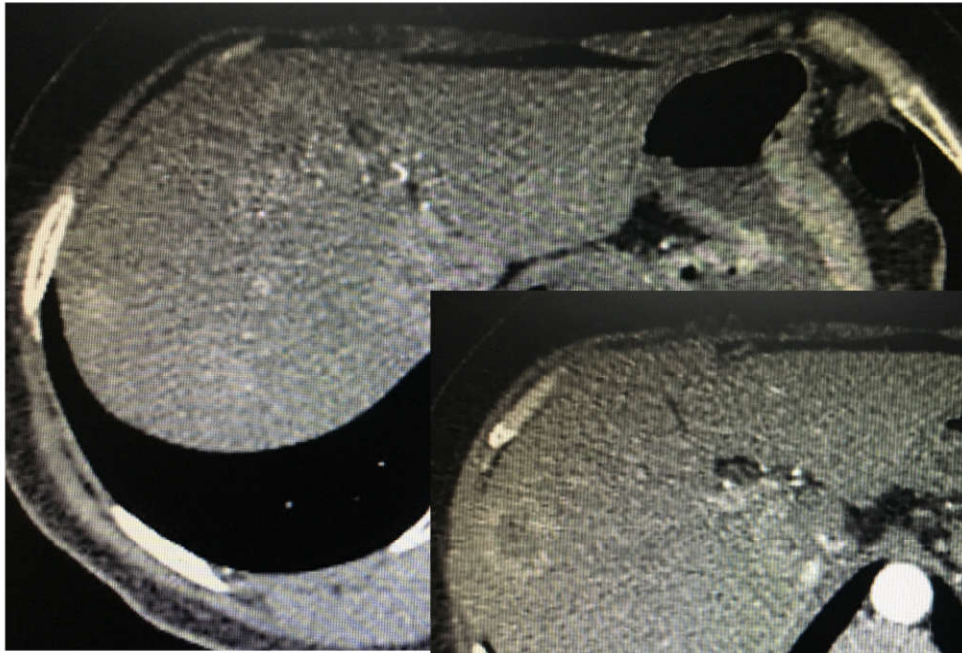

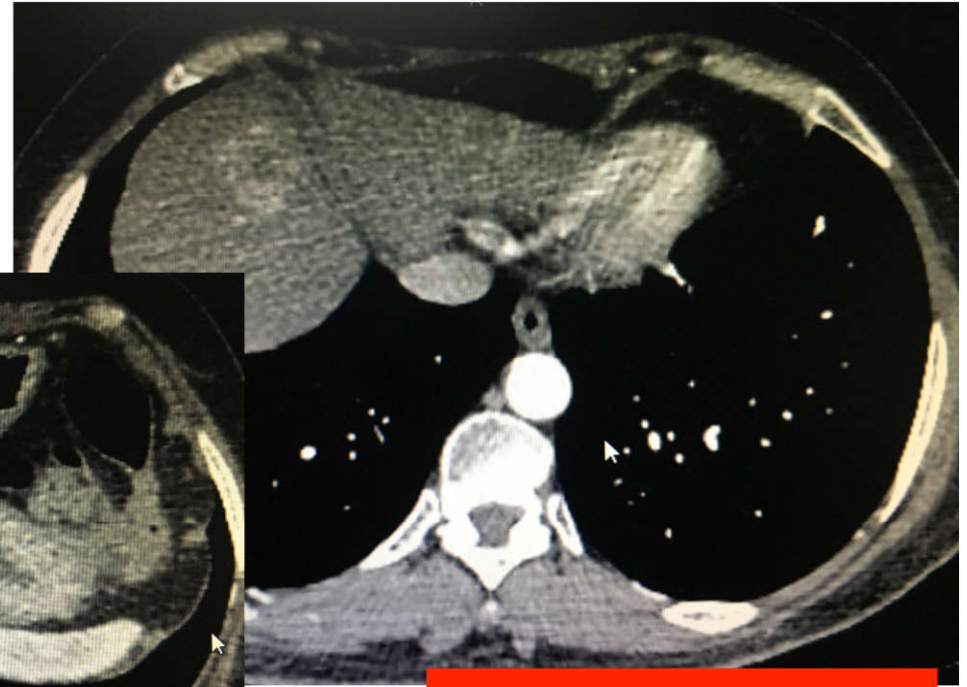

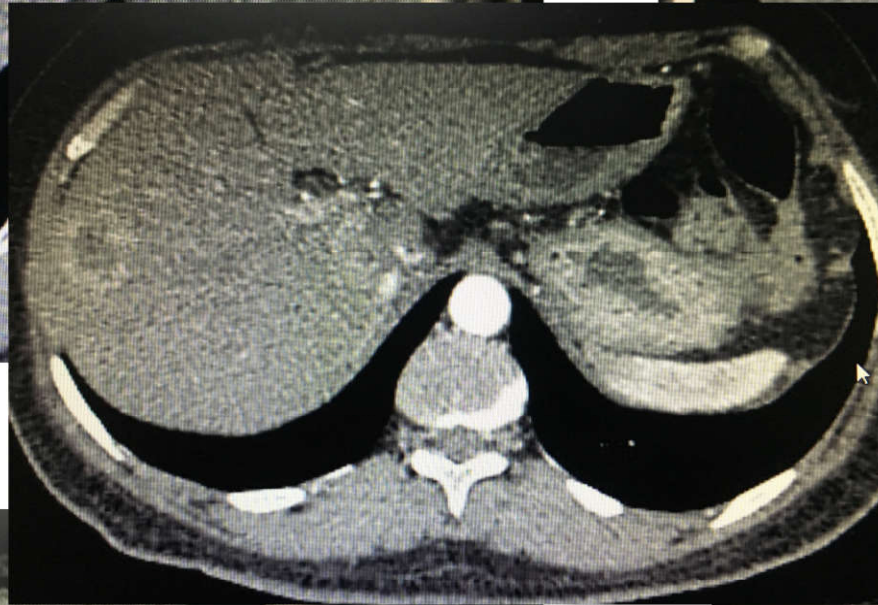

Resumo





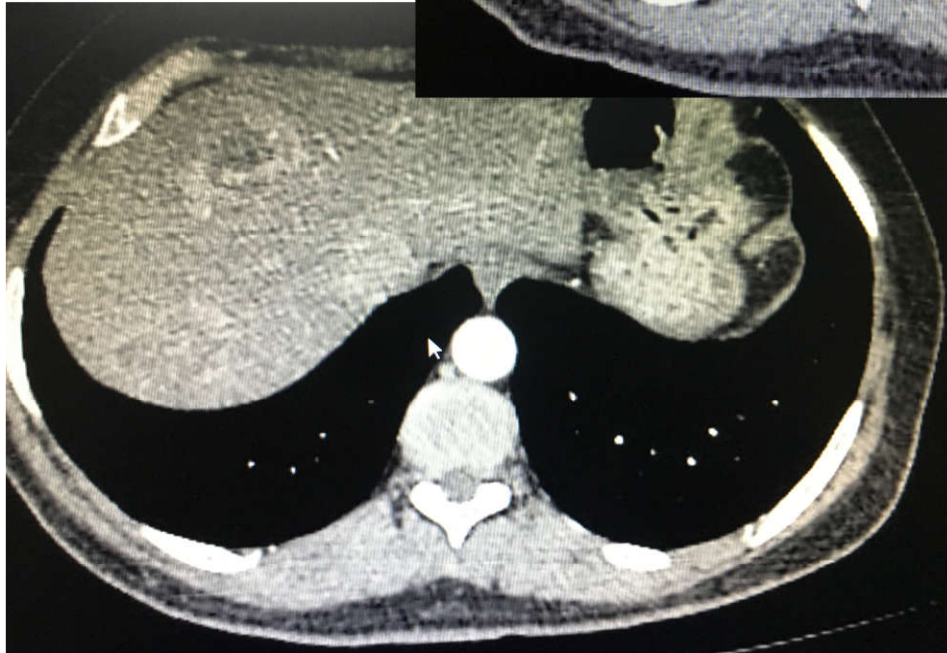

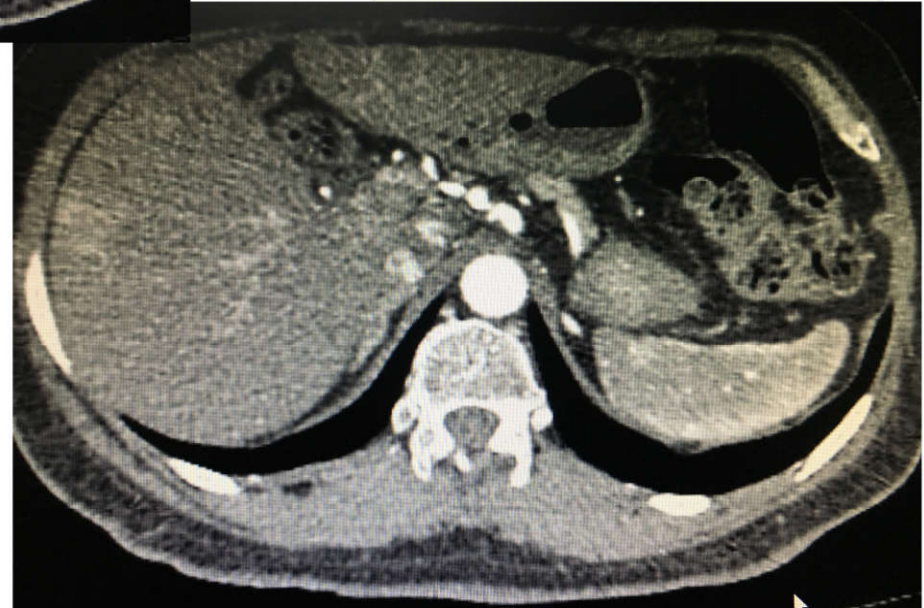

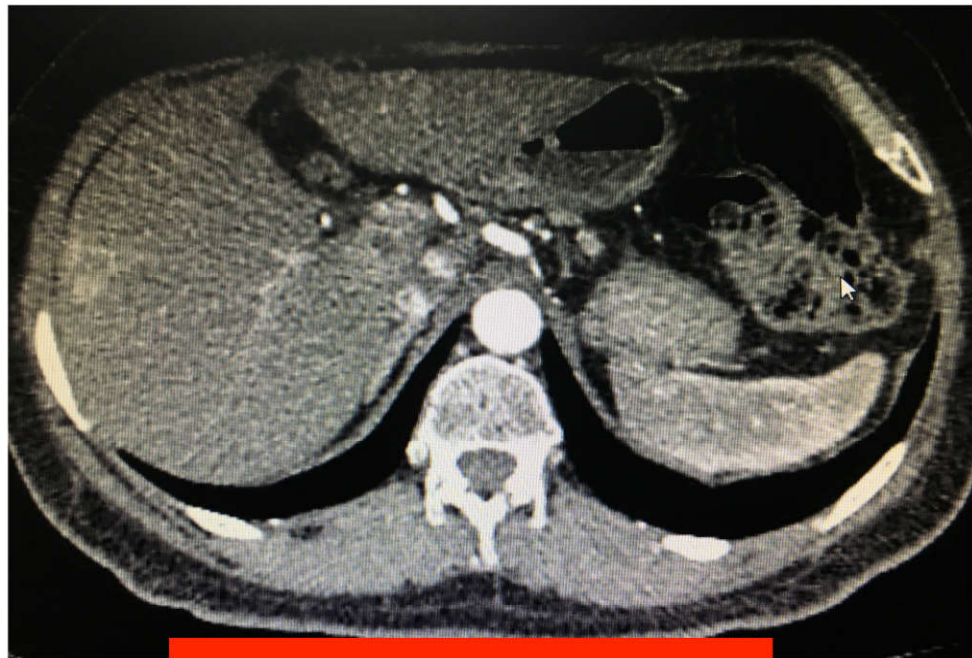

Caudado



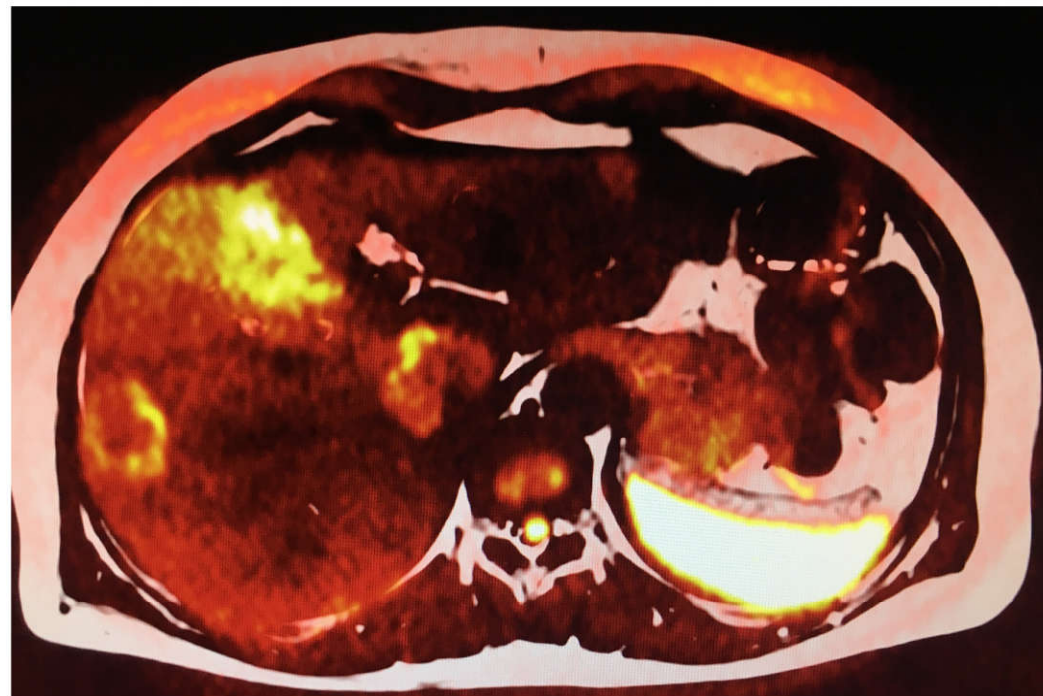

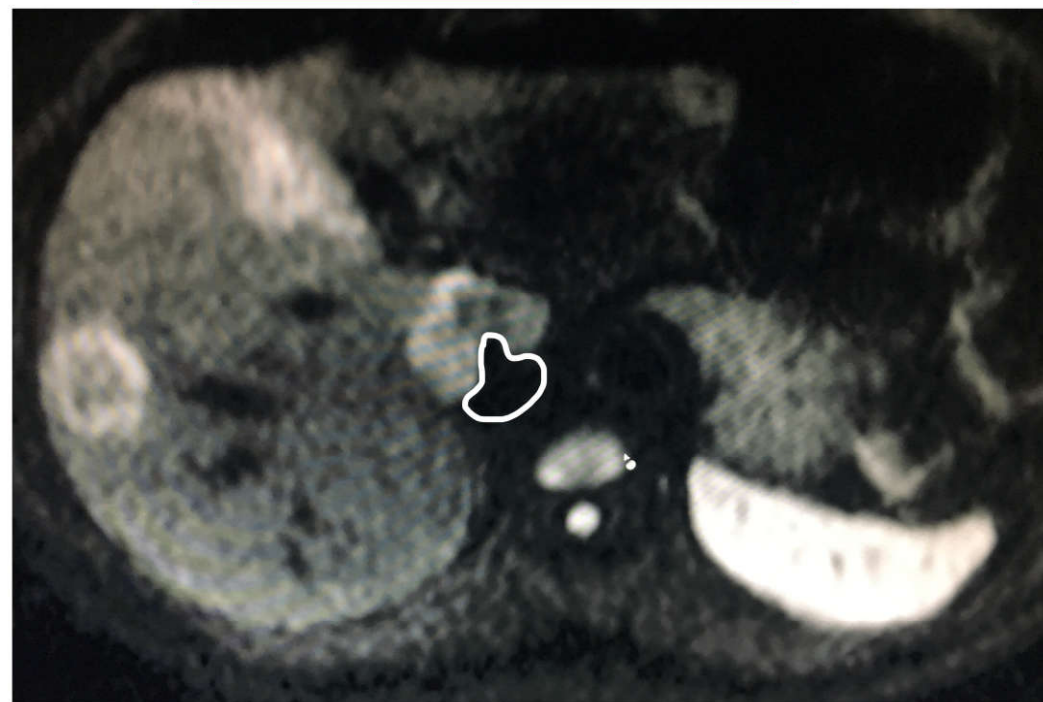

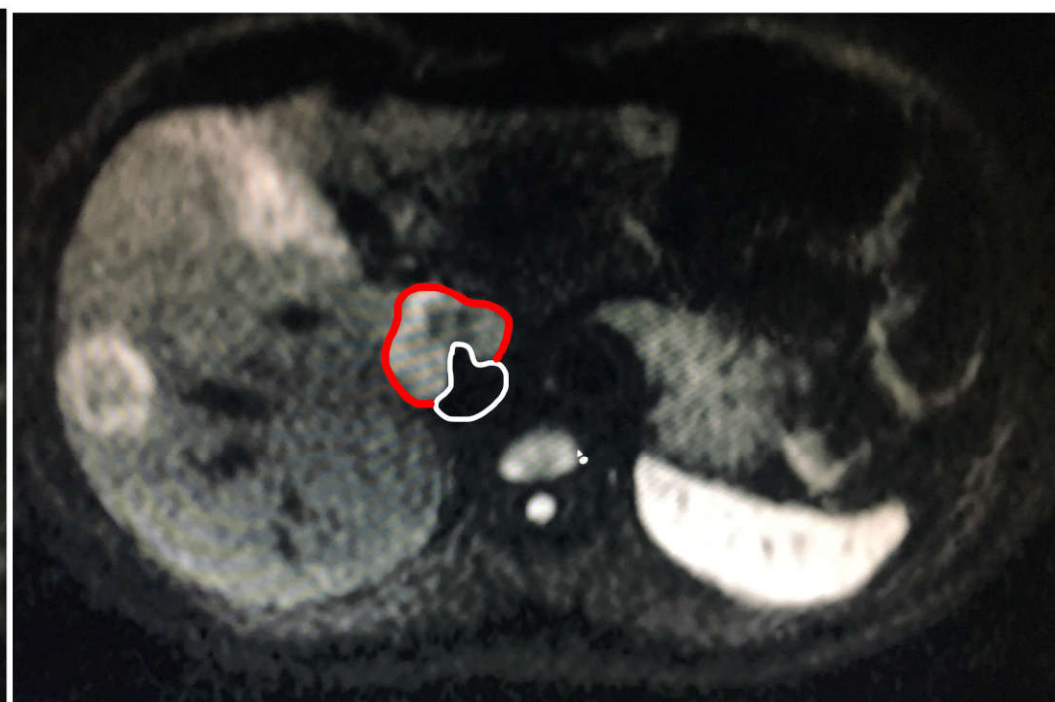

Exame de imagem

- ☐ Redução no diâmetro da maioria das lesões
- ☐ As outras parecem estáveis
- ☐ Distribuição bilobar
- ☐ As duas maiores:
 - VII, VIII – 3,4x3,1 cm
 - IV, VIII – 3,2x2,8 cm

Data	Hb	Ht	Leuc	Pla q	INR	TAP	U	Creat	AST	ALT	BT	FA	Gama GT	Alb	Ca 19.9	CEA	Alfa feto
30/11	14	42,7	3420	169	1,54	92	13	0,6	37	35	1,0	85	63	4,2	-	2,59	-

☐ CEA (08/08/18) : 43
☐ CEA (03/10/18) : 21.9
☐ CEA (07/01/19) : 4.96
☐ CEA (26/03/19) : 56.5
☐ CEA (20/05/19) : 142
☐ CEA (14/10/19) : 3.2

☐ KRAS SELVAGEM

☐ CONDUCTA

- ☐ QT + reavaliação
- ☐ Cirurgia
- ☐ Cirurgia + ARF
- ☐ Hepatectomia em dois tempos
- ☐ ALPPS
- ☐ Palição
- ☐ Outra

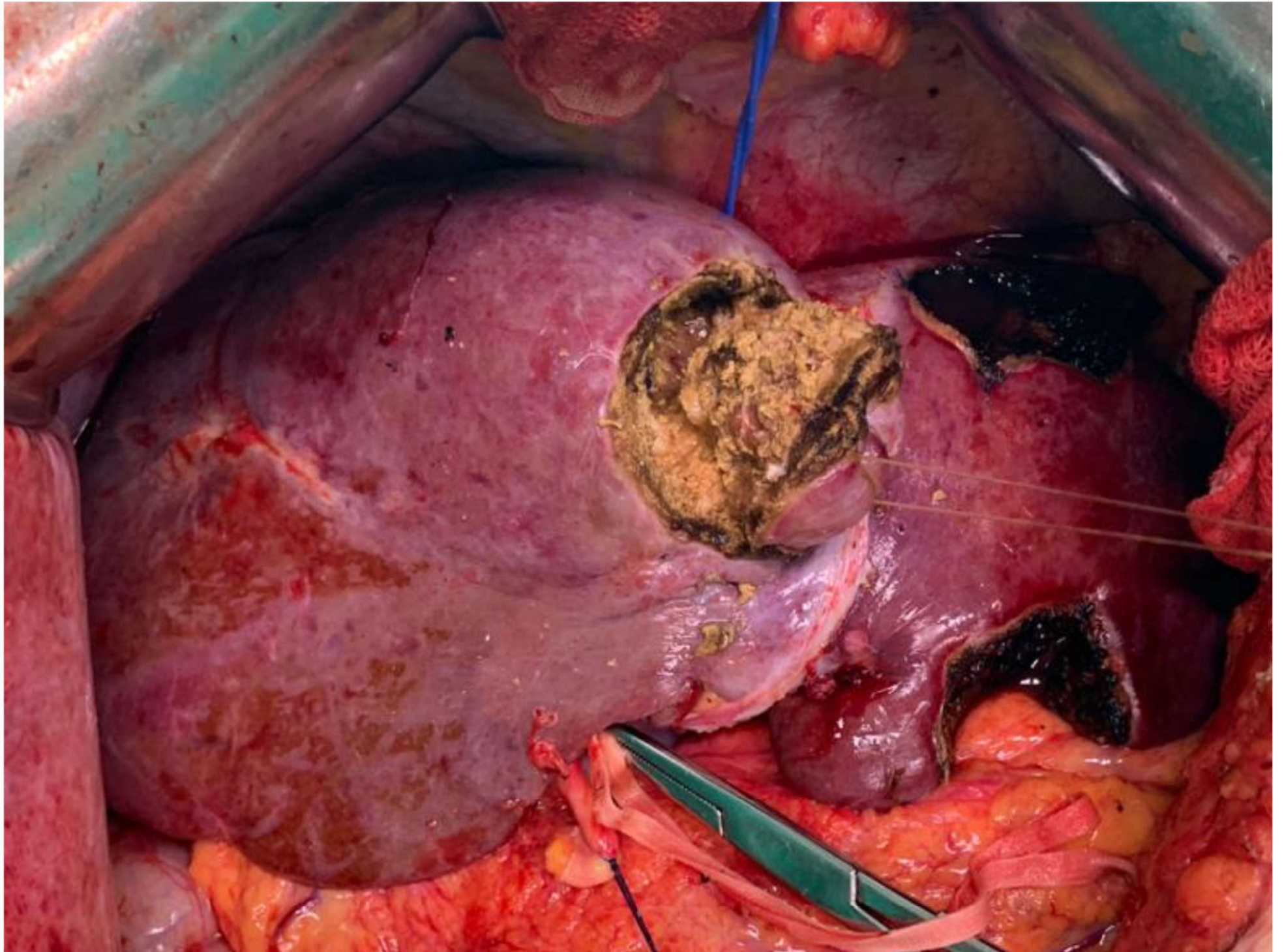

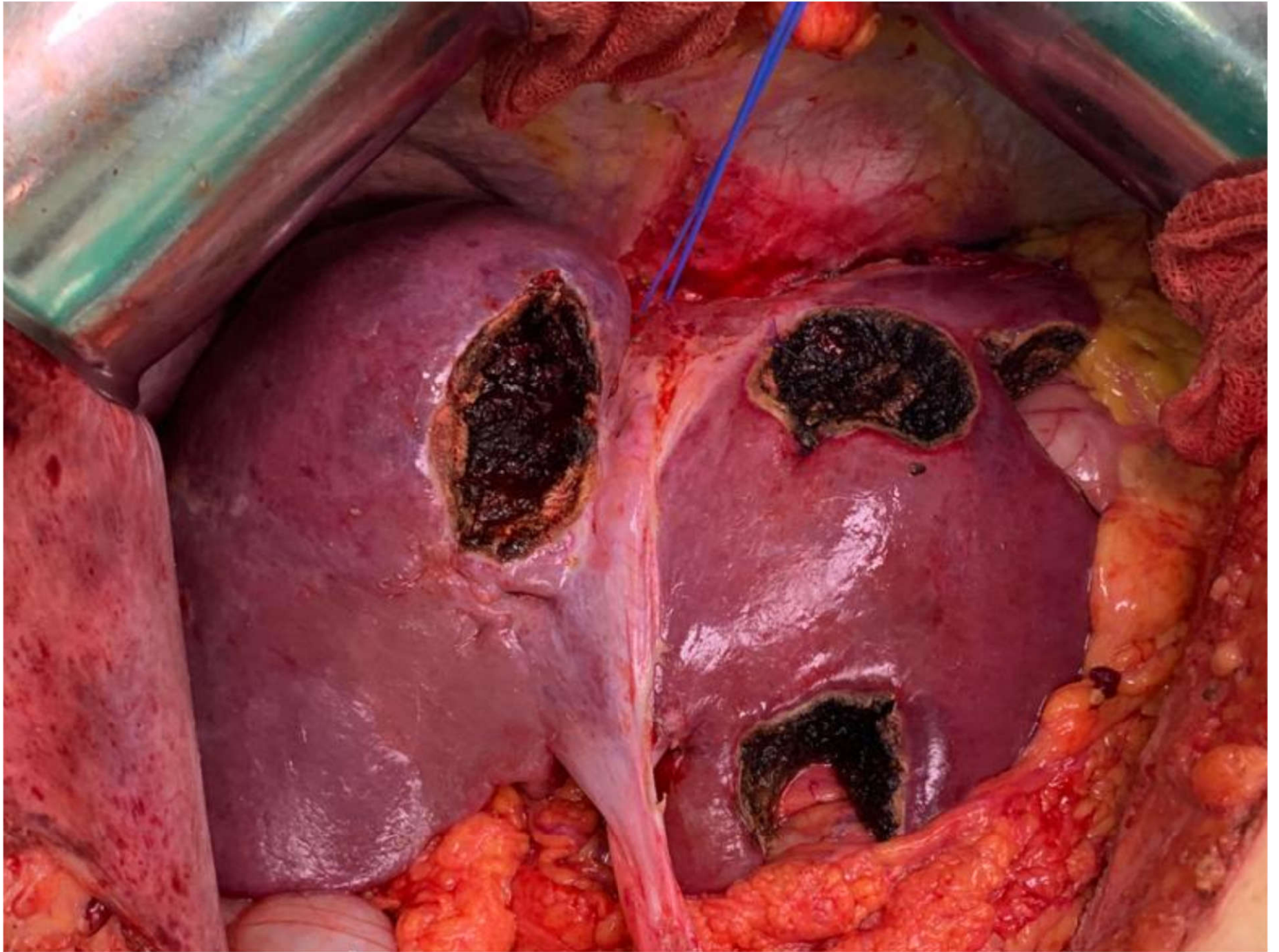

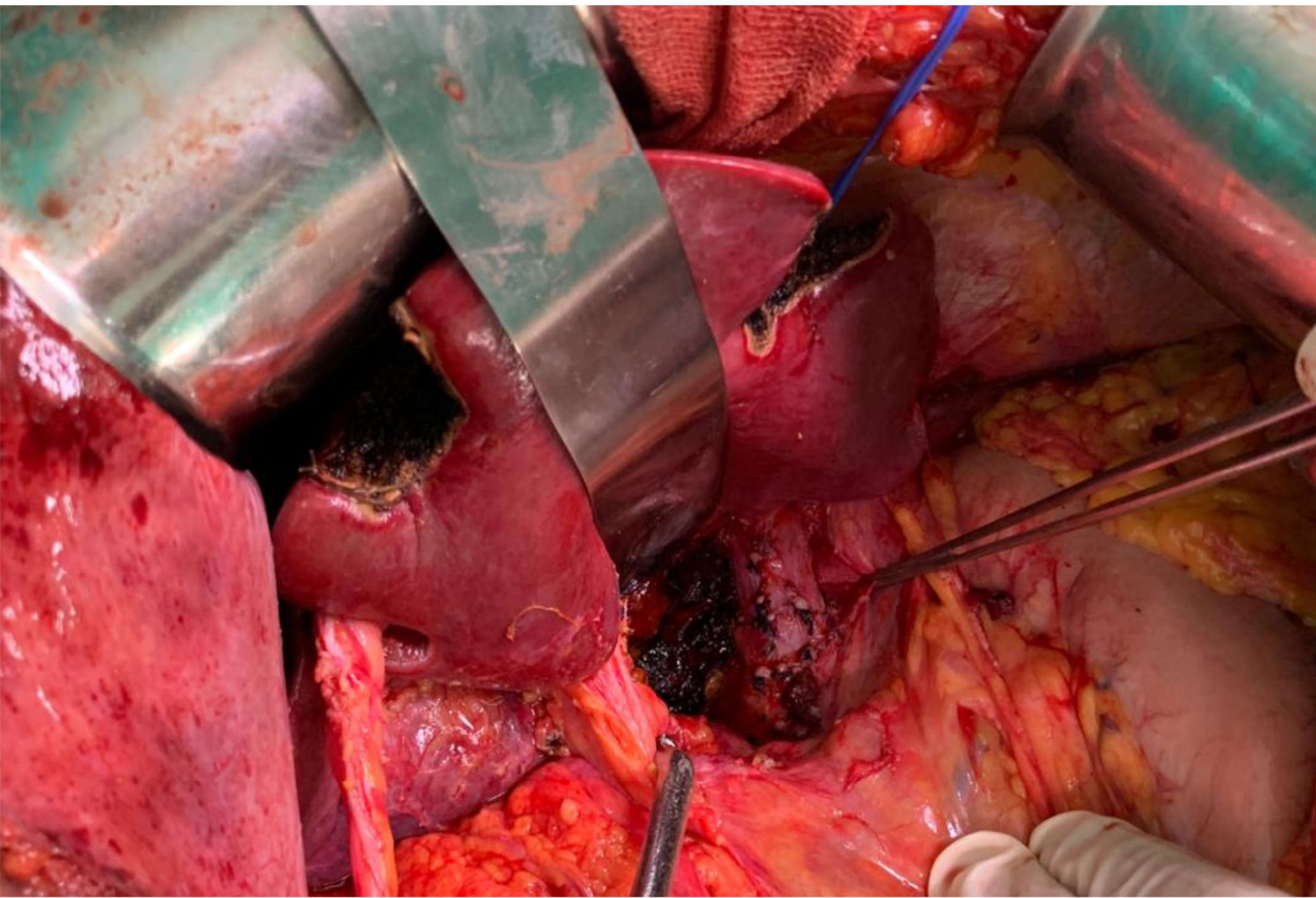

☐ CONDUCTA

- ☐ Ligadura do ramo portal
Posterior D
- ☐ Hepatectomia 6/7









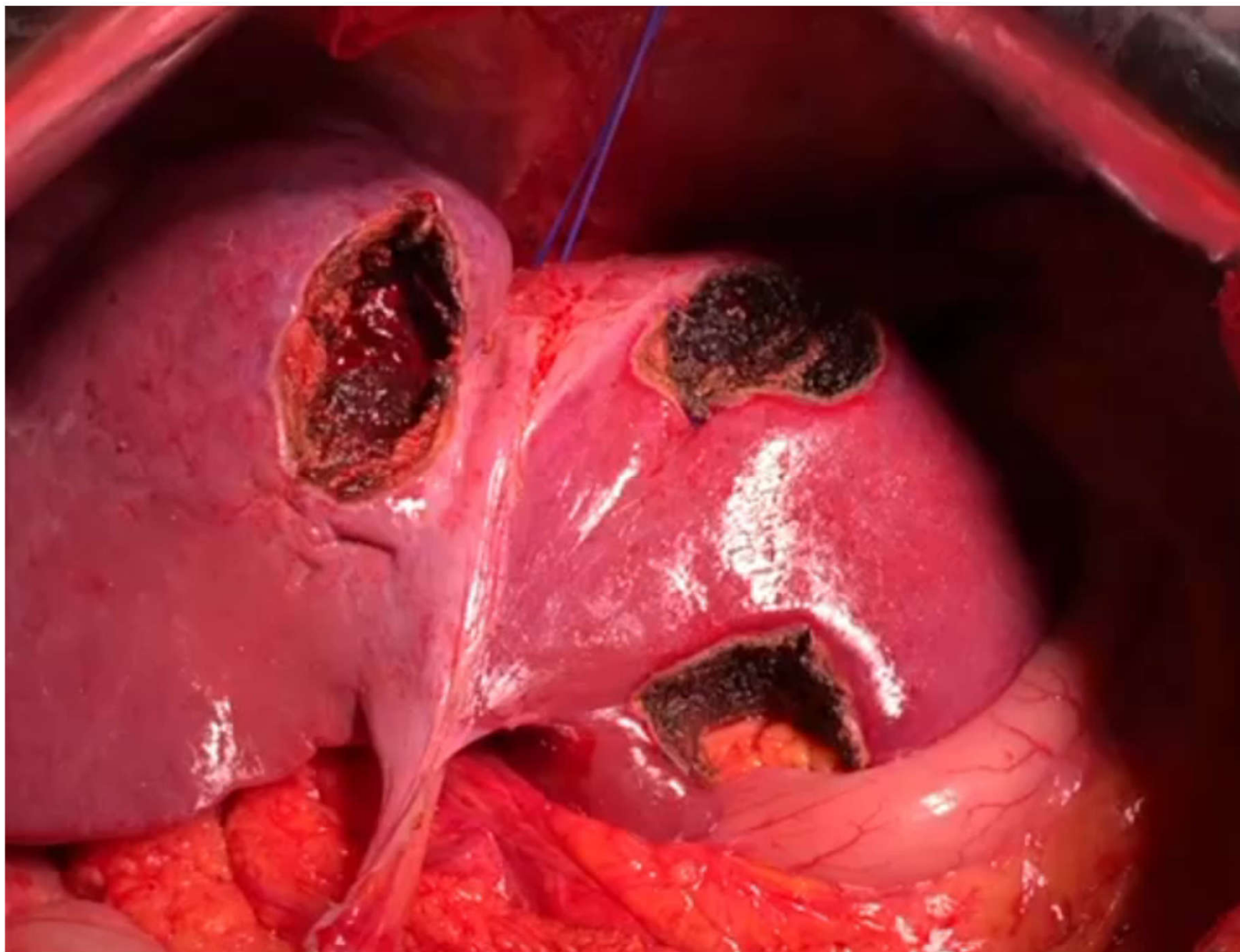

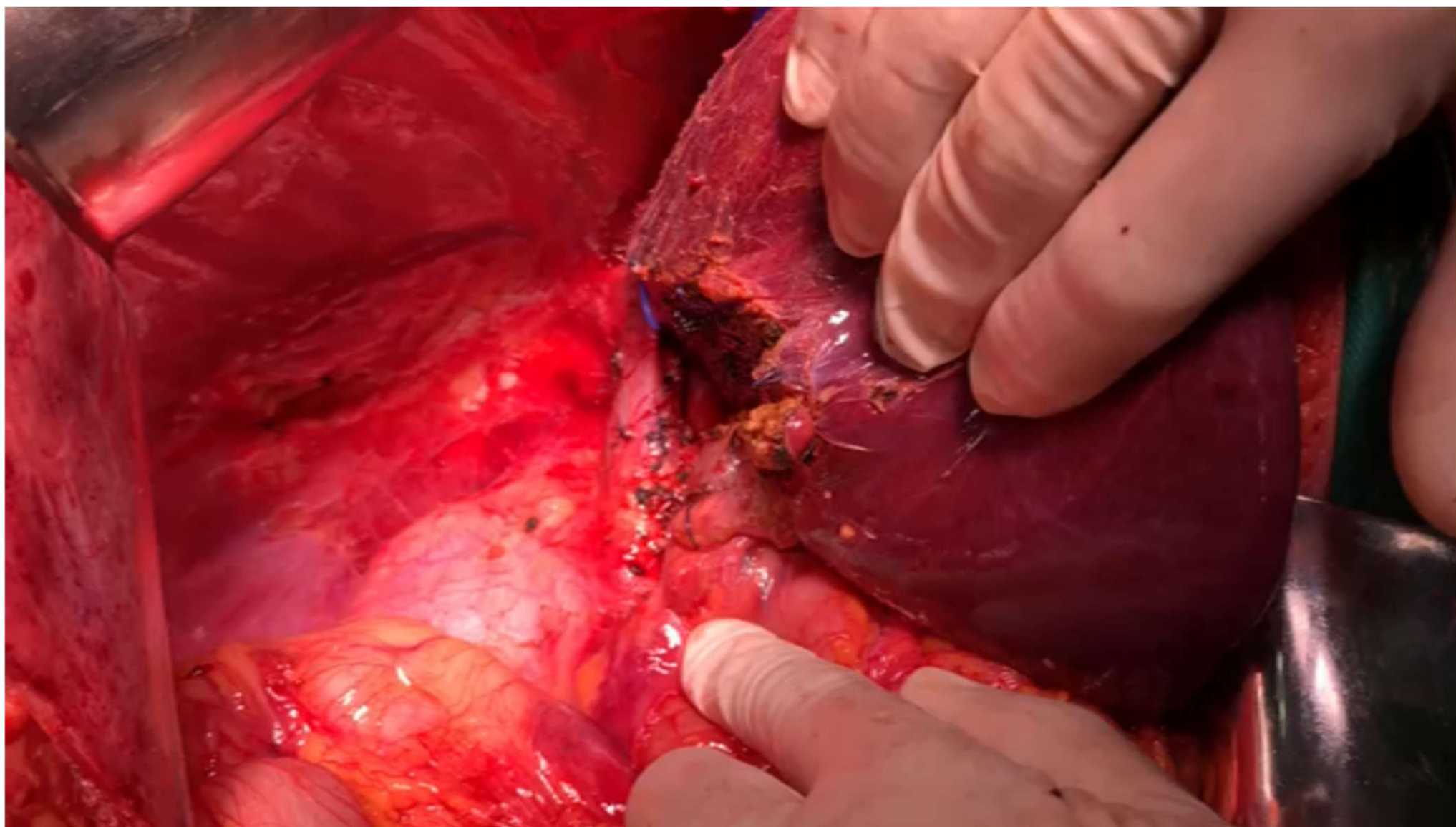

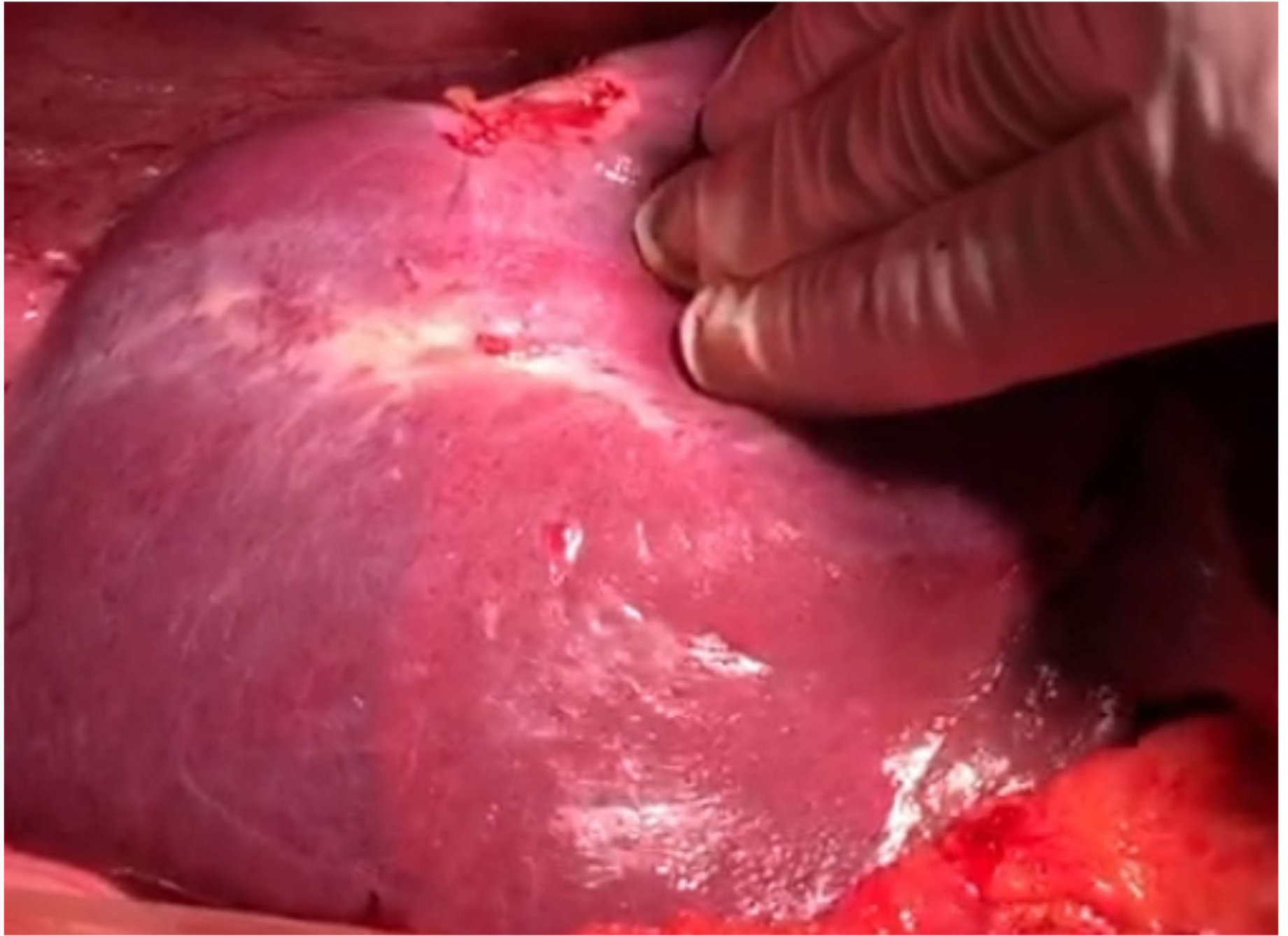

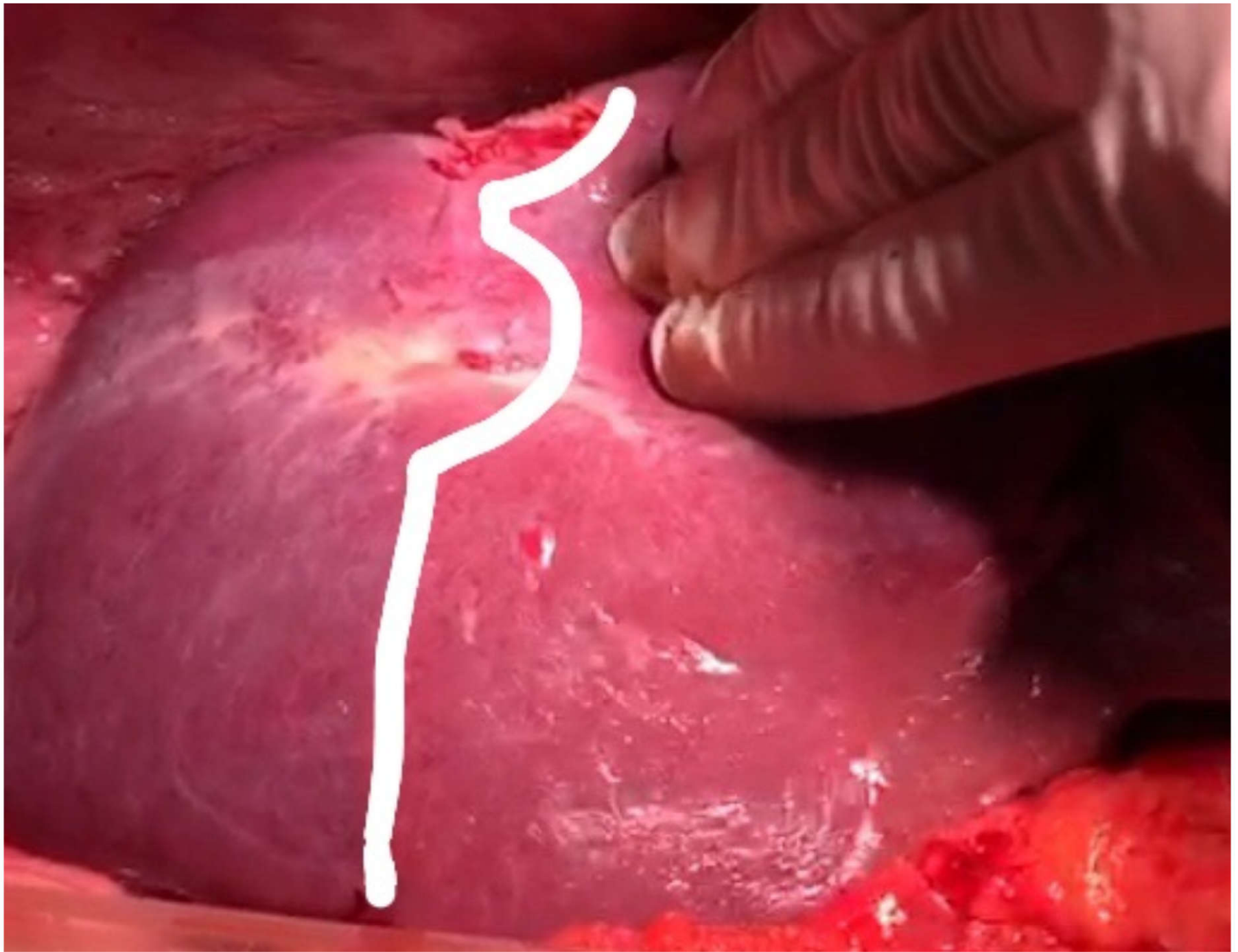

PÓS-OPERATÓRIO

- ☐ UTI 2 DIAS
- ☐ INTERNAÇÃO 9 DIAS
- ☐ CONTROLE – 3 MESES

Obrigado!

www.drorlandotorres.com.br